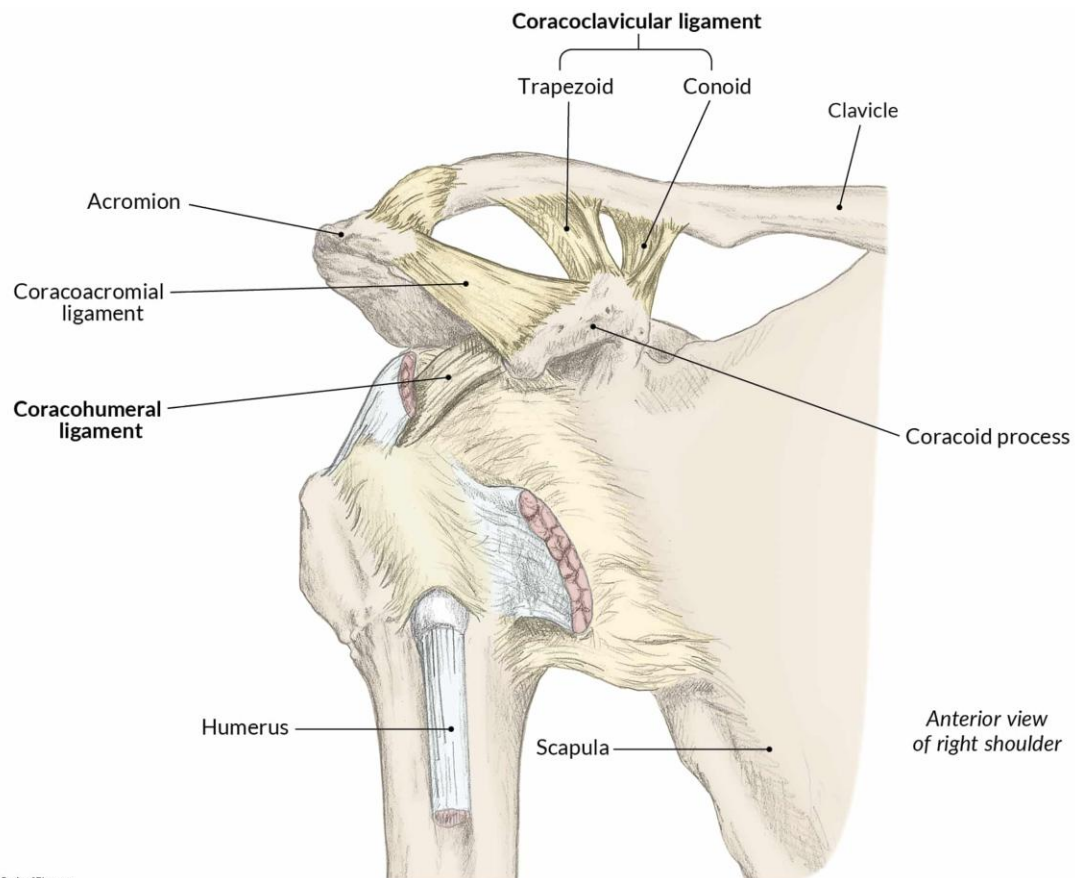
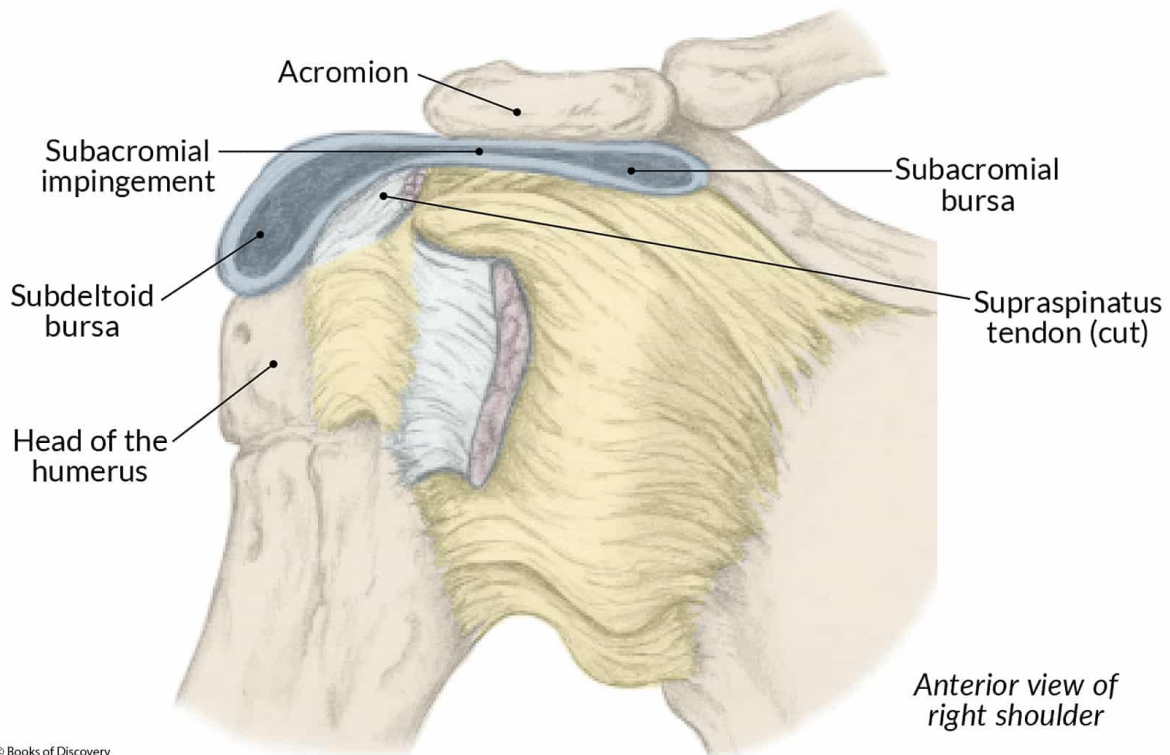
Normal anatomy

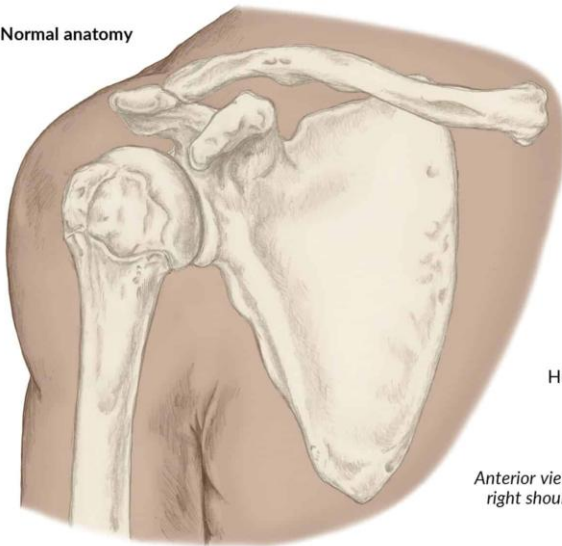

© Books of Discovery

Anterior dislocation



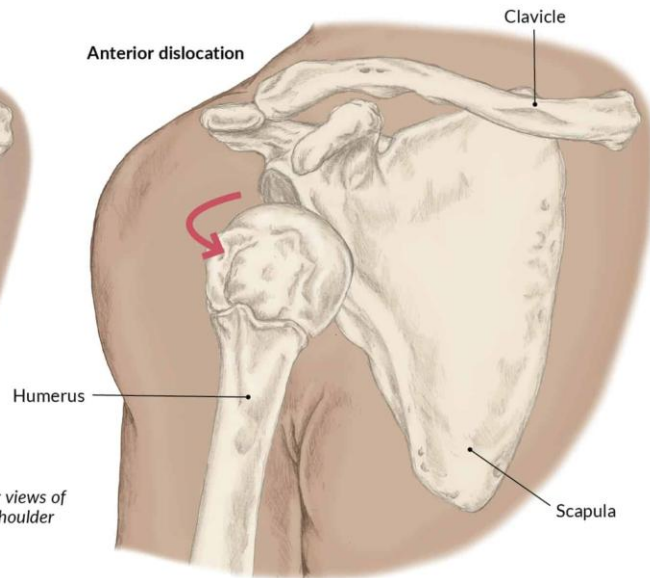

Anterior views of
right shoulder



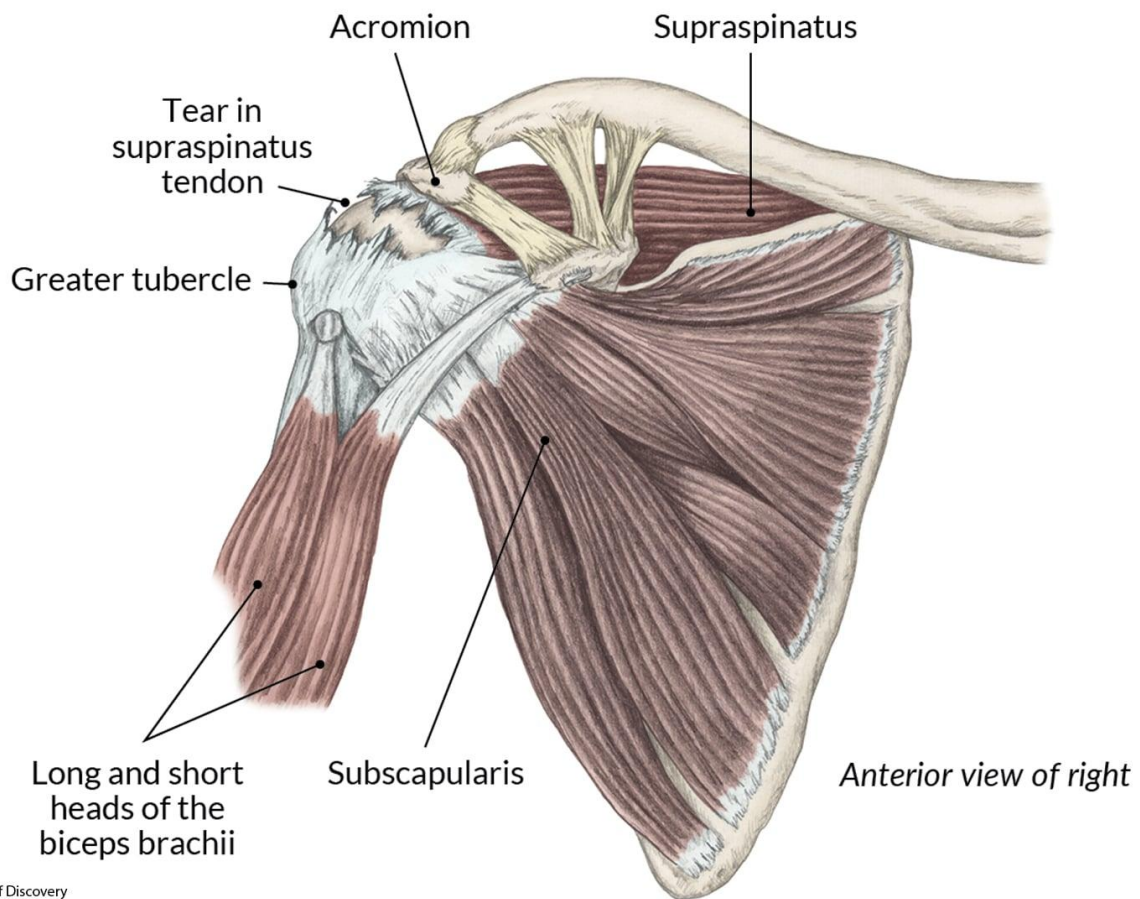

© Books of Discovery